



SAI KRIPA PATHOLOGY & X-RAY CENTRE



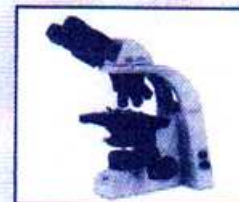

Reg. No. 127 & 128

Ambika Nagar, Opp. Shreeji Hospital Mandi Road, Jawar, Dist. Sehore (M.P.)

Mob. : 9691087647, 9926721406, 9753279663

COMPUTERISED AUTO-ANALYSER

द्वारा जाँच की जाती है।

REPORT

Dr. S.S. Bajaj

M.D. (Pathology)

Reg. No. 6410

Patient's Name : MR.NOSHAD BHAI Age/Sex : 38 Y/M
Ref. by : SELF Date: 10/12/2013

URINE EXAMINATION

TEST	RESULT	NORMAL VALUE
------	--------	--------------

Physical Examination

Quantity	20 ml	30 ml
Colour	Smoky	P.Yellow
Appearance	S.Turbid	Clear
Reaction	Alkaline	Acidic
Specific Gravity	1.042	1.003-1.035

Chemical Examination

Glucose, Sugar	Nil	Nil
Albumin, Protein	Trace	Nil
Occult Blood	Positive	Nil
Ketone	Nil	Nil
Bile Salts	Nil	Nil
Bile Pigment	Nil	Nil
Urobilinogen	Normal	Normal

MICROSCOPIC EXAMINATION OF CENTRIFUGALISED DEPOSIT

Leukocyte (Pus Cell)	7-8 /hpf	2-3/hpf
Epithelial Cells	3-4 /hpf	2-3/hpf Male 2-5/hpf Female
RBC	15-16 /hpf	Nil
Cast (A) Hyaline:	Nil	Nil
(B) Granular:	Nil	Nil
Bacteria	Nil	Nil
Crystals	Cal.Oxlate +	Nil
Trichomonas Vaginalis	Nil	Nil
Others	Nil	Nil

Note: All Pathological tests have technical and biological limitations. Please correlate clinically as well as with other investigative findings.
A review should be requested in case of any disparity. This Report is not valid for medicolegal purpose.

for S
Pathologist